RADIOLOGY REPORT FORMAT IN PESP- R

FOR GETTING RADIOLOGY REPORTS YOU SHOULD PURCHASE PESP-R SOFTWARE

PESP-R COST IS GIVEN IN PATHOGOLD OFFLINE PRODUCT SECTION

All formats of Xray, Ultrasound, Color Doppler, Echocardiology, Dental etc. are already available in the software





REG NO. : OPD / 35 UHID NO. : 35-03/08/2021-OPD AGE : 35 Years

NAME : Mrs. Pushpa Mistri SEX : Female

REF BY : Dr Geetanjali Purohit DATE : 03/08/2021

Ultrasound examination of Abdomen & Pelvis

Liver is normal in size, shape and echotexture. The intra hepatic portal radicles look normal. No focal lesion seen. Portal vein measures 10 mm.

The gall bladder is well distended with smooth outline. No obvious calculus detected. The CBD is normal.

Spleen is normal in size and echotexture. No focal lesion.

Pancreas is normal in size and echotexture.

Abdominal lymph nodes are not enlarged. Visualised bowel loops show normal peristalsis.

Right kidney: 10.3x4.3 cms Left kidney: 9.8x4.6 cms Both kidneys appear normal in size, shape and echogenicity. Corticomedullary differentiation is maintained bilaterally. No calculus, hydronephrosis, or perinephric pathology seen.

Urinary bladder is well distended and normal. Its wall shows normal thickness. No focal lesion or calculus seen.

Uterus measures 8.3x5.0x3.8 cms, is anteverted and is normal in size and echotexture. **Cu-T in situ**. No focal myometrial lesion seen.

Right ovary - 3.0x1.6 cm Left ov

Left ovary - 2.8x1.7 cm

Both ovaries are normal in size and echotexture. The adnexa are clear

No free fluid seen in peritoneal cavity.

Comment: -

No significant abnormality detected.

Suggest - further evaluation and follow up.

End of Report

- Landstone

Dr. Rajesh G





REG NO. : OPD / 45 UHID NO. : 45-20/07/2021-OPD AGE : 23 Years

NAME : Mrs. Rutuja Kudale SEX : Female

REF BY : Manoj Doshi DATE : 20/07/2021

Chest X ray PA views

Both lungs are normal.

Trachea is central in position.

Costophrenic angles are clear.

Cardiothoracic ratio is normal.

Cardiac silhoutte is well maintained.

Mediastinal and hilar regions are normal.

Both diaphragmatic domes are well visualised and normal.

Visualised skeleton and soft tissues around thoracic cage appear normal.

Comment: -

No significant abnormality detected.

Suggest clinical corelation and further evaluation

End of Report

Dr. Renuka Dhar

- Carond





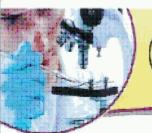

LIFE CARE DIAGNOSTICS

Ghari Master Complex, Tabalpur Chowk, Lodipur, Bhagalpur Mob.: 6294331592

REG NO. : OPD / 41

UHID NO.

: 41-14/07/2021-OPD

AGE

: 34 Years

NAME

: Mr. Mayur Garud

SEX

: Male

REF BY

: Dr H.B.Pingale

DATE : 14/07/2021

X ray Cervical Spine AP Lat Views

The vertebrae show normal density and architecture.

Intervertebral disc spaces appear well maintained.

Normal lordotic curvature seen.

The posterior elements and atlantoaxial articulation appear normal.

Pre and paraspinal soft tissues look normal.

No evidence of bony cervical rib noted.

Comment:

No significant abnormality detected.

Suggest clinical corelation and further evaluation

End of Report

Dr. Dharma Gupta



: Manoj Doshi

Miss. Ragini Bansod B.Sc. (Micro) ADMLT, MSBTE (MUM) Mr. Binay Biswas DMLT, B.Sc. (Micro)

DATE

Bajar Chowk, Near IDBI Bank, Vvahad (Bk). Mob. 8329369749, 8788193470 | 9:00 am to 8.00 pm

> **AGE** REG NO. : OPD / 2 UHID NO. : 2-02/08/2021-OPD : 40 Years

> NAME : Mrs. Bhakti Doshi SEX : Female

> > : 02/08/2021

Chest X ray PA views

Both lungs are normal.

REF BY

Trachea is central in position.

Costophrenic angles are clear.

Cardiothoracic ratio is normal.

Cardiac silhoutte is well maintained.

Mediastinal and hilar regions are normal.

Both diaphragmatic domes are well visualised and normal.

Visualised skeleton and soft tissues around thoracic cage appear normal.

Comment: -

No significant abnormality detected.

Suggest clinical corelation and further evaluation

End of Report

Dr. Shailesh Ranade

- Carond

Radiologist

Thanks for Reference Technologist





Ghari Master Complex, Tabalpur Chowk, Lodipur, Bhagalpur Mob.: 6294331592

REG NO. : OPD / 40

UHID NO.

: 40-07/07/2021-OPD

AGE

: 29 Years

NAME

Mrs. Ashwini Karvande

SEX DATE Female07/07/2021

REF BY

: Prashant V Patil

Hystero-salpingography

Procedure is carried out under strict aseptic precautions. No postprocedure complication.

Contrast opacification of uterus and fallopian tubes done using urograffin 60 %.

Uterus cavity appears normal in size, shape and outline. There is no evidence of any filling defect or mass effect seen.

Both tubes are of normal calibre and smooth outlines.

Bilateral free peritoneal spill of contrast is seen, suggestive of patent fallopian tubes.

No gross ovarian mass has been outined.

IMPRESSION:

Hysterosalpingography reveals normal study.

Suggesr further evaluation/Laparoscopy.

End of Report

Dr. Dharma Gupta









REG NO. : OPD / 66 UHID NO. : 66-01/07/2021-OPD AGE : 11 Years

NAME : Mst. Sarthak Sondkar SEX : Male

REF BY : Dr Siddhi Hospital DATE : 01/07/2021

Ultrasound examination of Abdomen & Pelvis

Liver is normal in size, shape and echotexture. The intra hepatic portal radicles look normal. No focal lesion seen. Portal vein is normal.

The gall bladder is well distended with smooth outline. No obvious calculus detected. The CBD is normal.

Spleen is normal in size and echotexture. No focal lesion.

Pancreas is normal in size and echotexture.

The aorta, inferior vena, cava, pre and para aortic regions look normal.

Abdominal lymph nodes are not enlarged.

Visualised bowel loops show normal peristalsis.

Right kidney: 8.3x3.3 cms Left kidney: 8.1x3.5 cms Both kidneys appear normal in size, shape and echogenicity. Corticomedullary differentiation is maintained bilaterally. No calculus, hydronephrosis, or perinephric pathology seen.

Urinary bladder is well distended and normal. Its wall shows normal thickness. No focal lesion or calculus seen.

Prevoid- 110 cc Postvoid- 25 cc.

No free fluid seen in the peritoneal cavity.

Comment:

No significant abnormality detected.

Suggest further evaluation and follow up.

End of Report

Dr. Renuka Dhar

Printed on:19/08/2021 10:28:40PM





CARE DIAGNOS

Ghari Master Complex, Tabalpur Chowk, Lodipur, Bhagalpur Mob.: 6294331592

REG NO. : OPD / 29 UHID NO.

: 29-07/07/2021-OPD

AGE : 80 Years

NAME : Mrs. Suman Gholap SEX : Female

DATE : 07/07/2021

/ COLOUR DOPPLER 2D ECHO

: Dr Gholap Seema

NAME SMT. SUMAN GHOLAP

AGE/ SEX: 80/F

DATE: 7/7/21

REF BY

REF-SUYOG HOSPITAL

M - Mode values

Doppler Values

AORTIC ROOT (mm) 32 PULMONARY VEL (m/sec)

LEFT ATRIUM (mm) 32

PG (mmHg)

AORTIC VEL (m/sec) 1.8 RV (mm)

IVS - S (mm) 11 PG/MG (mmHg)

LVID - D (mm) 46 MITRAL E WAVE (m/sec)

LVID - S (mm) 21 A WAVE (m/sec)

LVPW - D (mm) 11 TRICUSPID VEL. (m/sec) EJECTION FRACTION (%) 60%

PG (mmHg)

2D ECHO

Normal sized cardiac chambers.

Mild concentric LVH

NO RWMA, LVEF -60%

Aortic and mitral valve thickened and sclerosed.

Other valves normal

Intact IAS and IVS.

No clots, vegetations, pericardial effusion noted.

No e/o correction of aorta

DOPPLER

Trivial Mitral regurgitation .

No AS. Trivial AR

Grade I tricuspid regurgitation,

Mild Pulmonary hypertension (RVSP - 44 mm Hg)

IMPRESSION:

SCLERODEGENERATIVE AORTIC AND MITRAL VALVE DISEASE

GRADE I LVDD, MILD CONCENTRIC LVH

GRADE I TR WITH MILD PH

GOOD LV FUNCTION ,LVEF-60% .

End of Report

Dr. Dharma Gupta









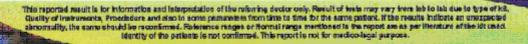

LIFE CARE DIAGNOSTICS

Ghari Master Complex, Tabalpur Chowk, Lodipur, Bhagalpur Mob.: 6294331592

REG NO. : OPD / 29

UHID NO.

: 29-07/07/2021-OPD

AGE

: 80 Years

NAME

: Mrs. Suman Gholap

SEX

: Female

REF BY

: Dr Gholap Seema

DATE : 07/07/2021

CAROTID DOPPLER

Carotid Doppler Examination was done using high frequency linear probe. B Mode & continous wave doppler examination was performed.

Both common carotid, carotid bulb, external & internal carotid arteries shows normal velocity triphasic flow.

Normal Intima, media thickness in both carotid arteries.

No thrombosis or occlusion in the arteries. No atherosclerotic plaque.

Both vertebral arteries shows normal flow pattern.

IMPRESSION:

Normal Carotid Doppler study.

No stenosis or Occlusion in the carotid arteries.

End of Report

Dr. Dharma Gupta

Radiologist





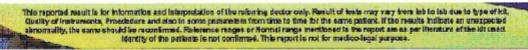

Printed on :18/08/2021 3:00:39PM









REG NO. : OPD / 35 UHID NO. : 35-03/08/2021-OPD AGE : 35 Years

NAME : Mrs. Pushpa Mistri SEX : Female

REF BY : Dr Geetanjali Purohit DATE : 03/08/2021

Ultrasound examination of Abdomen & Pelvis

Liver is normal in size, shape and echotexture. The intra hepatic portal radicles look normal. No focal lesion seen. Portal vein measures 10 mm.

The gall bladder is well distended with smooth outline. No obvious calculus detected. The CBD is normal.

Spleen is normal in size and echotexture. No focal lesion.

Pancreas is normal in size and echotexture.

Abdominal lymph nodes are not enlarged.

Visualised bowel loops show normal peristalsis.

Right kidney: 10.3x4.3 cms Left kidney: 9.8x4.6 cms

Both kidneys appear normal in size, shape and echogenicity.

Corticomedullary differentiation is maintained bilaterally.

No calculus, hydronephrosis, or perinephric pathology seen.

Urinary bladder is well distended and normal. Its wall shows normal thickness. No focal lesion or calculus seen.

Uterus measures 8.3x5.0x3.8 cms, is anteverted and is normal in size and echotexture. **Cu-T in situ**. No focal myometrial lesion seen.

Right ovary - 3.0x1.6 cm Left ovary - 2.8x1.7 cm

Both ovaries are normal in size and echotexture. The adnexa are clear

No free fluid seen in peritoneal cavity.

Comment: -

No significant abnormality detected.

Suggest - further evaluation and follow up.

End of Report

The same

Dr. Rajesh G Radiologist





Contact Us

+91 9011026090

info@birlamedisoft.com birlamedisoft@gmail.com LABORATORY & **DIAGNOSTICS CENTRE MANAGEMENT SYSTEMS**





